Answers: 1. Saggital view of a head. 2. Coronal view of a pelvis. 3. Transverse section of a chest. 4. Coronal view of a head. 5. Saggital view of an abdomen. 6. Coronal view of a shoulder.

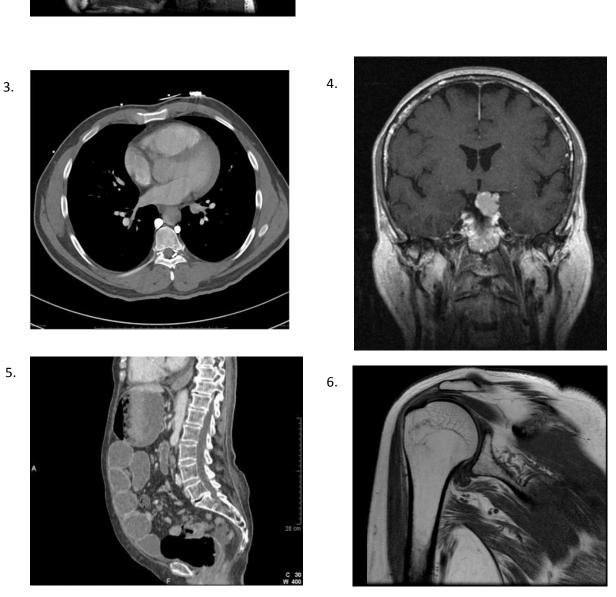

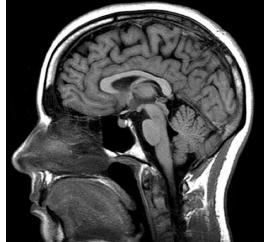

2.